# Translational Research Urology

Home Page: www.transresurology.com

# Case report

# An Unusual Extrarenal Renal Cell Carcinoma: Case Report

Fateme Guitynavard<sup>1</sup>, Seyed Habibollah Mousavibahar<sup>2</sup>, Fatemeh Dadkhah Tehrani<sup>3</sup>, Arezoo Eftekhar Javadi<sup>4</sup>, Hamidreza Zia<sup>1\*</sup>

<sup>1</sup>Urology Research Center, Tehran University of Medical Sciences, Tehran, Iran

<sup>2</sup>Urology and Nephrology Research Center, Hamedan University of Medical Sciences, Hamedan, Iran

<sup>3</sup>Department of Biomedical Engineering, Amirkabir University of Technology, Tehran, Iran

<sup>4</sup>Department of Pathology, Sina Hospital, Tehran University of Medical Sciences, Tehran, Iran

#### HIGHLIGHTS

- Rare cases of extrarenal RCC removed without any damage to the kidney.
- The kidney mass was seen above the junction of middle and upper renal bridges.
- Renal cell carcinoma (RCC) is the most common type of kidney tumor.

#### ARTICLE INFO

Document type: Case report Receive Date: 28 May 2019 Accept Date: 27 July 2019 Avaliable online: 23 August 2019 DOI: 10.22034/AU.2020.227372.1015 ©2019Transresurology. All right reserved.

#### ABSTRACT

#### Introduction

Renal cell carcinoma (RCC) is the most common type of kidney tumor. The extra-renal type has been previously reported only by few studies. In this type of RCC, cancerous tissue is present in regions other than the kidney. Here we present an isolated renal mass (RM), which was primarily diagnosed as an adrenal mass.

# Case presentation

A 52-year-old male presented with left flank pain, without weight loss, visible hematuria, and hydronephrosis was the case of this study. Computed tomography (CT) scan revealed a mass which could be either an adrenal tumor, retroperitoneal diagnosis, or a renal upper bridge tumor. The kidney mass was seen above the junction of middle and upper renal bridges. Its surrounding was liberated from the Gerota. The kidney mass was independent and encapsulated of the kidney but adhered to its surface. It was gradually released from the capsule and was extracted. The capsule beneath the mass was intact, and the site had no bleeding. The mass was then placed in endobag and removed from port ten and the entrance of port ten was sutured during a six-month followup there was no hydronephrosis and no evidence of urinoma around the kidney.

#### Conclusion

Rare cases of extrarenal RCC which attach to the kidney Can be removed without any damage to the kidney.

Keywords: Carcinoma; Renal Cell; Kidney Neoplasms; Malignancy

#### Introduction

Renal cell carcinoma (RCC) is one of the most common types of renal cancers, especially in Western countries (1). Although its incidence has annually increased during the last two decades, the overall mortality rates for RCC in most European countries have declined or stabilized from the early 1990s (2). Renal masses (RMs) are mainly detected through imaging modalities such as abdominal ultrasound

Corresponding Author: Hamidreza Zia

Email: ziahamidreza@gmail.com

Address: Urology Research Center (URC), Sina Hospital, Hassan Abad Sq., Tehran, Iran

(US), computed tomography (CT), or magnetic resonance imaging (MRI) (3). Symptoms such as flank pain, visible hematuria, and observable abdominal mass are rare today as indicators of RCC unless in advanced disease and poor conditions (4).

Extra-renal localization of RCC, which is defined as the occurrence of RCC in a lesion other than kidneys, is a rare case that has only been reported several times before. It was noted by other studies that the persistent mesodermal cells of renal lineage in the adrenal gland from fetal development, maybe the stem of these cancers (5). Previously this condition has been reported in different locations. The first case of extrarenal RCC was reported by Terada et al., as a clear cell RCC with no connection with renal tissue. He reported a possibility of association of this tumor with minute ectopic kidney (5). Hasan et al., demonstrated a nonmetastatic RCC, which was primarily diagnosed as an adrenal mass and was completely separated from renal tissue (6).

Additionally, extrarenal type 2 papillary renal cell carcinoma (PRCC) has been reported (7). Nunes et al., described an extrarenal RCC, which involved both adrenal glands metachronously (8). In another case report Costantino et al., presented a case of RCC with bilateral adrenal and liver metastasis without any detectable evidence of primary tumor in kidneys (9).

# Case presentation

A 52-year-old male presented with left flank pain, without a history of weight loss, visible hematuria, or hydronephrosis CT scan revealed a mass which could be either an adrenal tumor, retroperitoneal mass, or a renal upper pole tumor. The patient underwent ureteroscopy under general anesthesia and a urethral catheter was inserted. Then in the flank position, open access 10 mm trocar was inserted lateral to the nevus. After the gas insufflation phase, peritoneoscopy was performed. Two five-millimeter trocars were inserted laterally in the proper place. The colon was then medialized, and the ureter was observed in retroperitoneum. The ureter was released along the kidney pedicle, and then the renal artery was released (Figure 1). The kidney mass was seen above the junction of the middle and upper renal poles. Its surrounding tissues was released from the Gerota. Although the kidney mass was independent of the capsule, it adhered to its surface. It was gradually released from the capsule and was extracted. The capsule beneath the mass was intact, and the site had no bleeding. By low gas pressure, the interior abdomen was checked for hemorrhage. The mass was then placed in endobag and removed from the ten-millimeters port and the entrance site of this port was sutured. A double-J stent was inserted in the lithotomy position. In pathology examination, nuclear grade 3, rhabdoid features, and RCC were confirmed. And in immunohistochemistry examination was positive (Figure 2).

Six weeks after surgery double-J stent was removed. Ureteroscopy showed no evidence of stenosis. One month after the double-J stent's departure, an ultrasound was performed again. No evidence of hydronephrosis was seen. Duodenum around the kidney was significantly reduced and the patient had no complaints of flank pain, hematuria, or fever. Six months later, the patient underwent a spiral computed tomography scan of the abdomen and pelvis. There wa no evidence of hydronephrosis or urinoma around the kidney.

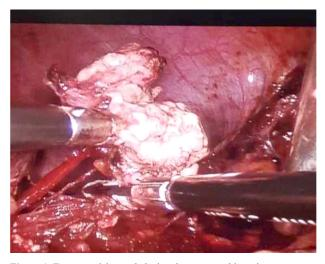

Figure 1. Tumor excision and closing the artery and its vein

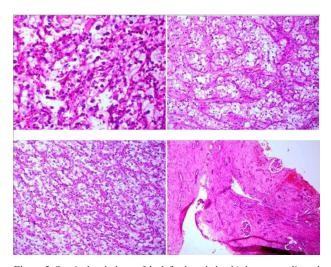

**Figure 2.** Surgical pathology of the left adrenal gland (e haematoxylin and eosin; f racemase). Both specimens presented the same IHC phenotype

#### Discussion

At first, based on ultrasound results it seemed that the extrarenal RCC tumor in our case is a part of the kidney but during surgery, we realized that was completely detached from the kidney with the independent capsule. Although RCC has been infrequently detected in ectopic and supernumerary kidneys, there are only a few reports of extrarenal RCC attached to the kidney (10). Extrarenal RCC defines as a type that exists in locations other than the normal native kidneys, likely arising from mesonephric remnants. It is the hypothesis that extrarenal RCC carcinoma probably arising from mesodermal embryonic remnants (11). In fact, through fetal kidney development, pronephros, mesonephros, and metanephros exist, while the only metanephros continues and converts to the metanephric blastemal that make the normal postnatal kidneys. Strangely, the kidneys and the adrenal cortex have their mutual ancestor, the intermediate mesoderm. However, some mesonephric structures can be kept in postnatal life (10, 12). These mesodermal cells of renal line, once situated ectopically in the adrenal gland, can developed susceptible for cancer transformation (10, 13). Extrarenal RCC is very occasional, and our case as the attached apparently to the kidney but detached completely is an interesting one. Radiologic and ultrasonographic examinations were not able to detect this detachment. There is suggested by G. Nunes and colleagues that primary extrarenal RCC can be detectable by endoscopic ultrasound with fine-needle aspiration (14).

#### **Conclusions**

Rare cases of extrarenal RCC which attach to the kidney can be removed without any damage to the kidney.

#### Authors' contribution

All authors had an equal contribution.

#### Acknowledgments

Special thanks to the Urology Research Center (URC), Tehran University of Medical Sciences (TUMS).

# **Conflict of interest**

All authors declare that there is not any kind of conflict of interest.

# Funding

There is no funding.

### **Ethical statement**

All authors ensured our manuscript reporting adheres to CARE guidelines for reporting of case reports.

#### Data availability

Data will be provided by the corresponding author on request.

#### **Abbreviation**

CT Computed tomography
MRI Magnetic resonance imaging
PRCC Papillary renal cell carcinoma

RCC Renal cell carcinoma

RMs Renal masses US Ultrasound

#### References

- Ferlay J, Colombet M, Soerjomataram I, Dyba T, Randi G, Bettio M, et al. Cancer incidence and mortality patterns in Europe: Estimates for 40 countries and 25 major cancers in 2018. 2018;103:356-87.
- Levi F, Ferlay J, Galeone C, Lucchini F, Negri E, Boyle P, et al. The changing pattern of kidney cancer incidence and mortality in Europe. 2008;101(8):949-58.
- Ljungberg B, Albiges L, Abu-Ghanem Y, Bensalah K, Dabestani S, Fernández-Pello S, et al. European association of urology guidelines on renal cell carcinoma: the 2019 update. 2019;75(5):799-810.
- Thorstenson A, Bergman M, Scherman-Plogell A-H, Hosseinnia S, Ljungberg B, Adolfsson J, et al. Tumour characteristics and surgical treatment of renal cell carcinoma in Sweden 2005–2010: a population-based study from the national Swedish kidney cancer register. 2014;48(3):231-8.
- Terada TJPi. Extra-renal clear cell renal cell carcinoma probably arising from mesodermal embryonic remnants. 2012;62(4):291-3.
- Roumina Hasan SK, Monappa V, Ayachit AJUa. Primary extra-renal clear cell renal cell carcinoma masquerading as an adrenal mass: A diagnostic challenge. 2015;7(4):513.
- Li Y, Qiu X, Li W, Yang Y, Yang R, Zhao X, et al. Primary Extrarenal Type 2 Papillary Renal Cell Carcinoma: A Case Report. 2019:123:e1-e3
- Nunes G, Pinto-Marques P, Sequeira P, Mendonça EJG-PJoG. Primary Extrarenal Renal Cell Carcinoma: A Unique Diagnosis Performed through Endoscopic Ultrasound. 2019;26(5):378-80.
- Costantino C, Thomas GV, Ryan C, Coakley FV, Troxell MLJIu, nephrology. Metastatic renal cell carcinoma without evidence of a renal primary. 2016;48(1):73-7.
- Terada T. Extra-renal clear cell renal cell carcinoma probably arising from mesodermal embryonic remnants. Pathology international. 2012;62(4):291-3.
- Terada T. Extra-renal clear cell renal cell carcinoma probably arising from mesodermal embryonic remnants. Pathol Int. 2012;62(4):291-3.
- Nunes G, Pinto-Marques P, Sequeira P, Mendonça E. Primary Extrarenal Renal Cell Carcinoma: A Unique Diagnosis Performed through Endoscopic Ultrasound. GE Port J Gastroenterol. 2019;26(5):378-80.
- 13. Chawla A, Rao M, Ithawala M, Philipraj J, Sasidharan K. Synchronous renal cell carcinoma in supernumerary and ipsilateral kidneys. Bju International. 2002;90:e11-e.
- Nunes G, Pinto-Marques P, Sequeira P, Mendonça E. Primary Extrarenal Renal Cell Carcinoma: A Unique Diagnosis Performed through Endoscopic Ultrasound. GE-Portuguese Journal of Gastroenterology. 2019;26(5):378-80.

#### Author (s) biosketches

Guitynavard F, PhD, Urology Research Center, Tehran University of Medical Sciences, Tehran, Iran.

Email: f\_guitynavard@ymail.com

Mousavibahar SH, PhD, Urology and Nephrology Research Center, Hamedan University of Medical Sciences, Hamedan, Iran. Email: <a href="mailto:shmousavibahar@gmail.com">shmousavibahar@gmail.com</a>

**Dadkhah Tehrani F**, MSc, Department of Biomedical Engineering, Amirkabir University of Technology, Tehran, Iran.

Email: mahsal374@aut.ac.ir Eftekhar Javadi A, PhD, Department of Pathology, Sina Hospital, Tehran University of Medical Sciences, Tehran, Iran.

Email: afjavadi99@gmail.com

Zia H, MD, Urology Research Center, Tehran University of Medical Sciences, Tehran, Iran.

Email: ziahamidreza@gmail.com

#### Copyrights

©2019 The author(s). This is an open access article distributed under the terms of the Creative Commons Attribution, which permits unrestricted use, distribution, and reproduction in any medium, as long as the original authors and source are cited. No permission is required from the authors or the publishers.



#### How to cite this article

Guitynavard F, Mousavibahar SH, Dadkhah Tehrani F, Eftekhar Javadi A, Zia H.An Unusual Extrarenal Renal Cell Carcinoma: Case Report. Translational Research in Urology. 2019 Jul 23;1(1):23-26.

DOI: 10.22034/au.2020.227372.1015

URL: <a href="http://www.transresurology.com/article\_106624.html">http://www.transresurology.com/article\_106624.html</a>

